

**Patient Information**

**Patient ID:** JD-MAY-2019  
**Patient Name:** John Doe  
**Date of Birth:** 20-Jan-1965  
**Gender:** Male  
**Submission Date:** 2019-May-03 10:36

**General Information**

**Referring Location:** Eyenuk Inc  
**Referring Provider:** Dr. Paul Smith  
**Encounter ID:** 01  
**EyeArt Control ID:** 123764  
**Dilation Status:** Non Dilated

**Diabetic Retinopathy Screening Summary**

**Screening Result:** Positive for vision threatening diabetic retinopathy.

**Right Eye:** Signs of Proliferative DR [4.1] with macular edema detected



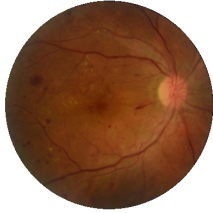

Macula Centered



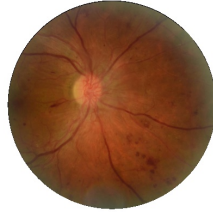

ONH Centered

**Left Eye:** Signs of Proliferative DR [4.1] with macular edema detected



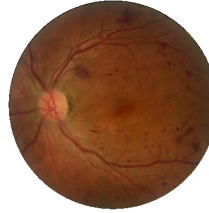

Macula Centered



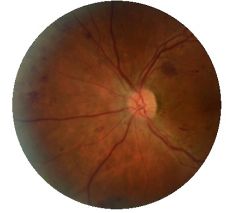

ONH Centered

\*Do not use the above thumbnail images for diagnostic purposes.

**ICD-10 Diagnosis Codes**

**E11.3513** Type 2 diabetes mellitus with proliferative diabetic retinopathy with macular edema, bilateral

**Plan and Recommendations**

Immediate referral to ophthalmologist for evaluation of vision threatening diabetic retinopathy.

As per ADA recommendations, emphasize the importance of controlling blood sugar, cholesterol and blood pressure as well the importance of routine follow-up with an ophthalmologist regardless of whether visual symptoms are present or absent.

**Comments**

**Left Eye:** None

**Right Eye:** None

Report Date: 2019-May-03 10:37